Coccidioidomycosis



In today's presentation we will cover information regarding the organism that causes coccidioidomycosis and its epidemiology. We will also talk about the history of the disease, how it is transmitted, species that it affects (including humans), and clinical and necropsy signs observed. Finally, we will address prevention and control measures, as well as actions to take if avian coccidioidomycosis is suspected. [Photo: This photomicrograph revealed the presence of, thin, septate, hyaline or glass-like hyphae, from which numerous, thick-walled *Coccidioides immitis* arthroconidia have sprouted. The average arthrospore measures 3.0 x 4.5µm, and is barrel-shaped. Source: Dr. Lucille K. Georg/CDC Public Health Image Library]

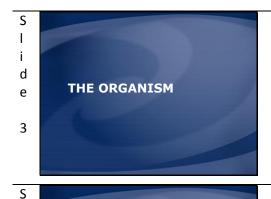

The Organism

• Dimorphic, soil-borne fungi - Coccidioides immitis - C. posadasii

T

i

d

е

4

Minor differences

 None in pathogenicity
 Grows in semiarid regions

 Esp. with sandy, alkaline soil
 Also extreme temperatures and high salinity Coccidioidomycosis is caused by the dimorphic, soil-borne, fungi Coccidioides immitis and C. posadasii. Coccidioides immitis (typically found in California) and Coccidioides posadasii (typically found outside California). C. immitis and C. posadasii differ in some characteristics such as their tolerance to heat and salt, but no differences in their pathogenicity have been recognized. C. immitis and C. posadasii are soil saprophytes (an organism, especially a fungus or bacterium, that grows on and derives its nourishment from dead or decaying organic matter) that grow in semiarid regions with sandy, alkaline soils. In their mycelial (mold) form, these organisms can grow under environmental extremes, including alkaline conditions, extreme temperatures and high salinity, that other organisms cannot tolerate; however, they compete poorly with other soil fungi and bacteria outside their usual niche. [Photo: (Top) Magnified 500X, this photomicrograph revealed the presence of thin, septate, hyaline or glass-like hyphae, from which numerous, thick-walled Coccidioides immitis arthroconidia have sprouted. The average arthrospore measures 3.0 x 4.5 µm, and is barrelshaped. (Bottom) This photomicrograph revealed the presence of a round, thick-walled, spherule-staged Coccidioides immitis fungal organism. Source: Lucille Georg/CDC Public Health Image Library]

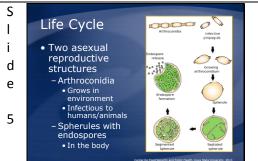

Coccidioides spp. are propagated by two asexual reproductive structures – arthroconidia (arthospores) and endospores. Arthroconidia are produced by the mold form growing in the environment, and are dispersed by the wind. They germinate to form new mycelia if the environmental conditions are appropriate. Arthroconidia are also infectious for humans and animals, which are accidental hosts. Mature arthroconidia are extremely resistant to adverse conditions, and can survive for months or years in the soil and dust. Inside the body (usually in the lungs), arthroconidia become spherules. As each spherule enlarges, endospores develop inside it. The spherule eventually ruptures and releases the endospores, which develop into new spherules. Endospores can also spread to other parts of the body in the blood or lymph, causing disseminated disease. If they reach the environment, endospores can form a new mold. [Photo: Life cycle of *Coccidioides*. Source: Sauabh Patil/Wikimedia Commons]



Coccidioidomycosis was discovered in Argentina in1892, in a soldier with cutaneous lesions. The disease, which is commonly known as Valley Fever, was further described in the 1930s in people who migrated to the San Joaquin Valley from the Midwest—particularly those escaping the "Dust Bowl" in Texas and Oklahoma. The disease was also studied in people affected by World War II, such as military recruits, prisoners of war, and persons of Japanese descent who were moved to camps and other areas of endemicity. Coccidioidomycosis is notifiable in 15 states, and continues to be a public health problem in endemic areas such as Arizona and California. (Source: http://cid.oxfordjournals.org/content/44/9/1202.full) [Photo: Map showing the location of San Joaquin Valley in California. Source: California.gov]



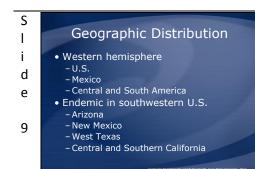

Coccidioides spp. occur in the Western Hemisphere, at latitudes between 40°N and 40°S, from California to Argentina. The distribution of these organisms is patchy. They are endemic in the southwestern U.S., including Arizona (where the incidence in humans is particularly high), parts of New Mexico, Texas (west of El Paso), and the central and southern portions of California, especially the San Joaquin Valley. The endemic area extends into Mexico, and foci of infection have been detected in Central and South American countries including Argentina, Colombia, Guatemala, Honduras, Venezuela, Paraguay and Brazil. C. immitis seems to be restricted to California, but it might exist in some adjacent areas of Baja California (Mexico) and Arizona. C. posadasii is found in the remaining regions. Whether the ranges of these two organisms overlap is not known.

This CDC map of the United States shows geographic variation in the prevalence of coccidioidin sensitivity in young adults. In areas of endemicity, the percent of reactors is highest. [Photo: Map shows areas in the U.S. that are endemic for Coccidioidomycosis. Source: CDC Coccidioidomycosis in the US Southwest at http://www.cdc.gov/fungal/pdf/cocci-fact-sheet-sw-us-508c.pdf]

Risk Factors for Infection

Endemic Areas in the U.S.

Areas Endemic for Coccidioidomycosi

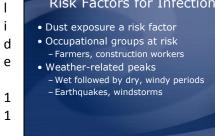

Individuals exposed to large amounts of dust have higher infection rates. Occupational risk groups include farmers, construction workers and archaeologists. Coccidioidomycosis is seasonal, and its incidence peaks at different times in different areas, depending on the weather patterns. The number of cases increases when a wet period, followed by a dry and windy season, results in increased growth of the fungus followed by windborne dispersion of the arthrospores. Major epidemics occur intermittently, and have been associated with large earthquakes and windstorms. The incidence of coccidioidomycosis appears to be increasing in the U.S. In Arizona, the number of new cases per 100,000 population grew from approximately 12 in 1995 to 58 in 2005.

Risk Factors for Infection

i	 Immunocompromised persons at ris
d	 HIV-1 patients with decreased CD4 T cell counts
e	– Organ transplant patients

- Lymphoma patients
- People receiving long-term
- corticosteroids Pregnant women
- 2

1

S

T

S

L

i

d

e

1 0

S

– Elderly

Immunocompromised persons are particularly susceptible to coccidioidomycosis. In endemic areas, this disease is common among patients who are infected with HIV and have decreased CD4 T cell counts. In the only published prospective study, which was conducted in the 1980s, almost 25% of HIV infected patients developed symptomatic coccidioidomycosis within approximately 3.5 years of monitoring. Better control of the HIV virus with antiretroviral drugs appears to have decreased the severity and incidence of coccidioidomycosis since that time. Other groups at increased risk for serious illness include organ transplant patients, lymphoma patients, people who are receiving longterm corticosteroids, pregnant women, especially in the third trimester, and the elderly. Host genes, especially MHC class II genes, seem to be important in the risk of dissemination, and an African or Asian (especially Filipino) background increases the risk of severe illness.

S I d e 1 3	 Morbidity and Mortality: humans Southwest U.S. Prevalence 10-70% Ilness severity 60% cases asymptomatic to mild 60% cases become ill 90% infections limited to lungs Case fatality rate Varies with location of organism and treatment 	Depending on the region, 10-70% of the population in the southwestern U.S. has been infected by this organism. The severity of the illness is highly variable. In 60% of cases, the infection is asymptomatic or so mild that it is not recognized; the remaining 40% become mildly to severely ill. About 90% of patients have infections limited to the lungs and recover without sequelae. The case fatality rate for disseminated coccidioidomycosis varies with the location of the organisms and the treatment. Meningitis occurs in 30-50% of patients with untreated disseminated disease, and it is almost invariably fatal without prolonged or lifelong therapy. People who have recovered from coccidioidomycosis are resistant to reinfection.
S I d e 1 4	<section-header><section-header><figure><figure><figure></figure></figure></figure></section-header></section-header>	[Photo: Histogram of human cases of Coccidioidomycosis (Valley Fever) in the U.S. from 1995-2011. Source: CDC Coccidioidomycosis in the US Southwest at http://www.cdc.gov/fungal/pdf/cocci-fact-sheet-sw- us-508c.pdf]
S I d e 1 5	<text><figure><text></text></figure></text>	[Photo: Geographic distribution of coccidioidomycosis in persons >65 years of age, United States, 1999-2008. Values are number of cases/100,000 persons-years. Source: Geographic Distribution of Endemic Fungal Infections among Older Persons, United States. John W. Baddley , Kevin L. Winthrop, Nivedita M. Patkar, Elizabeth Delzell, Timothy Beukelman, Fenglong Xie, Lang Chen, and Jeffrey R. Curtis. Emerging Infectious Diseases. 2011;17(9). Available at: http://wwwnc.cdc.gov/eid/article/17/9/10-1987-f2.htm]
S I d e 1 6	TRANSMISSION	
S I d e 1 7	 Dransmission Humans, animals= accidental hosts Routes of transmission Inhalation Inculation (penetrating objects) Dust-covered fomites Oust-covered fomites Direct transmission between people or animals very rare 	<i>Coccidioides</i> arthroconidia are infectious for humans and animals, which are accidental hosts. In the vast majority of cases, people or animals are infected by inhalation. Aerosolization of arthroconidia increases when contaminated soil is disturbed by humans (as in an archaeological dig or construction site) or by natural causes such as earthquakes or dust storms. Epidemics can occur when heavy rains, which promote the growth of mycelia, are followed by drought and winds. Arthroconidia can also be inoculated directly into skin, bone or other tissues by penetrating objects, but this seems to be uncommon. Dust-covered fomites have been suspected in cases that occur outside the endemic area, when there is no history of travel to these regions.

S

I

i

d

е

1

8

Transmission

Coccidioidomycosis is ordinarily not transmitted directly between people or animals; however, there are exceptions. One person was infected during the necropsy of a horse, and another was apparently infected through broken skin while embalming a person. Recently, localized coccidioidomycosis was reported in a veterinary assistant who had been bitten by a cat. In all three cases, the infection was acquired from a person or animal with disseminated disease. *Coccidioides* spp. can be transmitted in transplanted organs. In mares, it is possible that coccidioidal abortion results from ascending infections via the vagina.

As previously described, in the environment, *Coccidioides* sp. exists as a mold (1) with septate hyphae. The hyphae fragment into arthroconidia (2), which measure only 2-4 μ m in diameter and are easily aerosolized when disturbed (3). Arthroconidia are inhaled by a susceptible host (4) and settle into the lungs. The new environment signals a morphologic change, and the arthroconidia become spherules (5). Spherules divide internally until they are filled with endospores (6). When a spherule ruptures (7) the endospores are released and disseminate within surrounding tissue. Endospores are then able to develop into new spherules (6) and repeat the cycle.

[Photos: Biology/Transmission of Coccidioidomycosis. Source: Centers for Disease Control and Prevention at http://www.cdc.gov/fungal/coccidioidomycosis/causes.html]

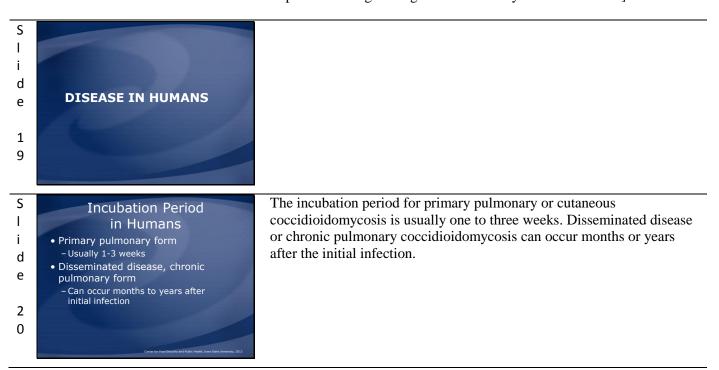

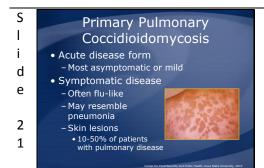

Acute infections in the lungs (primary pulmonary coccidioidomycosis) can be asymptomatic or so mild that they are unrecognized. In symptomatic cases, the illness is often flu-like, with fever, fatigue, malaise, headache, sore throat, coughing and/or pleuritic chest pain. Overt signs of pneumonia may also be seen. Approximately 10-50% of patients with pulmonary disease develop skin lesions. An erythematous, macular rash may occur in the early stages, and hypersensitivity reactions can cause erythema nodosum or erythema multiforme. Erythema nodosum, which is characterized by tender, reddened nodules on the lower extremities, usually suggests that the prognosis is good.

[Photo: Erythema nodosum lesions on skin of back due to hypersensitivity to antigens of *Coccidioides immitis*. Source: CDC Public Health Image Library.]

S Primary Pulmonary L Coccidioidomycosis i Severe disease more common if immunosuppressed d Mild cases often self-limited е Pulmonary nodules may persist 2 – Incidental finding on chest x-rays 2 Distinguish from other conditions

Severe respiratory disease, with high fever, dyspnea and hypoxemia, is uncommon in healthy people, but more frequent in individuals who are immunocompromised. It may progress to acute respiratory distress syndrome or respiratory failure. Milder cases of primary pulmonary coccidioidomycosis are self-limited and often resolve within a few weeks, although the fatigue may persist for weeks or months. A condition that mimics septic shock has also been reported, and has a high mortality rate. Nodules, which are often solitary, or thin-walled cavities may persist after the resolution of pulmonary disease. They are usually an incidental finding on chest x-rays, but must be distinguished from neoplasia and tuberculosis or other granulomatous conditions.

[Photo: This chest x-ray shows the effects of a fungal infection, coccidioidomycosis. In the middle of the left lung (seen on the right side of the picture) there are multiple, thin-walled cavities (seen as light areas) with a diameter of 2 to 4 centimeters. To the side of these light areas are patchy light areas with irregular and poorly defined borders. Source: Medline Plus at

http://www.nlm.nih.gov/medlineplus/ency/imagepages/1600.htm]

In progressive pulmonary coccidioidomycosis, the clinical signs do not resolve, but develop into chronic and progressive disease. Nodular or cavitary lesions, cavitary lung disease with fibrosis, or miliary pulmonary dissemination may be seen. Even when the lungs are extensively involved, the disease usually remains limited to the respiratory tract.

S	Progressive Pulmonary
Ι	Coccidioidomycosis
i	 Clinical signs do not resolve
d	 Chronic and progressive disease
	Lesions
е	- Nodular or cavitary in lungs
	- Cavitary lung disease with fibrosis
2	– Miliary pulmonary dissemination
_	Disease usually limited to
3	respiratory tract
	Center for Food Security and Public Health. Iowa State University.

-			
	isser	mins	atod
	19961		lleu

- Coccidioidomycosis
- Small percentage of cases
- d Often acute

S

I

i

е

2

4

Can be rapidly fatal without treatment
 May also progress slowly
 Periods of remission and recurrence

Tissues affected

 Skin, regional lymph nodes, bones, joints, visceral organs, testes
 Clinical signs vary Disseminated coccidioidomycosis occurs in a small percentage of cases, and may develop weeks, months or years after the primary infection. It is usually acute, and can be rapidly fatal without treatment, but it may also progress more slowly with periods of remission and recurrence. The skin, regional lymph nodes, bones and joints are most often affected in humans, but virtually any tissue or organ including the visceral organs and testes may be involved. The clinical signs vary with the affected tissues. A wide variety of lesions may be seen when the fungus disseminates to the skin. The head, neck and chest are most often involved. The lymph nodes and musculoskeletal system can also be affected.

S I d e 2 5	 Disseminated Coccidioidomycosis: Coccidioidal Meningitis Symptoms Fever, headache, cognitive impairment Inflammation can lead to vasculitis, stroke, or hydrocephalus Untreated cases Death almost always within 2 years Other possible outcomes Encephalitis, mass-occupying lesions, brain abscesses, aneurysms 	In people, dissemination to the central nervous system (CNS) usually results in coccidioidal meningitis. The symptoms may include fever, headache and signs of meningeal irritation. Cognitive impairment or personality changes are possible, and inflammation can result in complications of vasculitis, stroke or hydrocephalus. Untreated cases of coccidioidal meningitis almost always end in death within two years. Less often, dissemination to the CNS may result in encephalitis, mass- occupying lesions, brain abscesses or aneurysms.
S I d e 2 6	 Primary Cutaneous coccidioidomycosis enare eaused by direct skin inoculation eaused by direct skin inoculation enarchiform ulcerated nodule/plaque enarchiform ulcerated nodule/plaque enarchiform ulcerated nodule/plaque often heals spontaneously if immunocompetent 	Primary cutaneous coccidioidomycosis, the result of direct inoculation into the skin, is rare. The initial lesion may be a chancriform ulcerated nodule or plaque. The infection spreads along the lymphatic vessels, and may be accompanied by regional lymphadenopathy. The lesions often heal spontaneously within a few weeks if the person is immunocompetent. Osteomyelitis can be caused by direct inoculation of the bone from a penetrating object.
S I d e 2 7	 Coccidioidomycosis in the Immunosuppressed More susceptible to infection Previous infections can be reactivated Symptoms of disease Fatal pulmonary disease most common Other sites may be affected if organism disseminates 	Coccidioidomycosis is more likely to be serious in immunocompromised patients, especially those who have defective cell-mediated immune responses. A previous infection can also be reactivated if a person becomes immunosuppressed. HIV-1 patients with low CD4 T cell counts are at risk for disseminated or severe coccidioidomycosis. Overwhelming pulmonary disease, which is frequently fatal, is common in this group. If the organism disseminates, it may be found in multiple sites. In addition to the skin, bones, lymph nodes and meninges, other tissues such as the spleen, genitourinary system, thyroid gland, pancreas, adrenal glands, brain and transplanted organ may be involved.

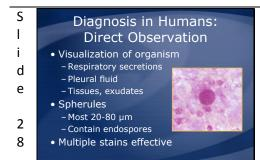

Coccidioidomycosis can be diagnosed by visualizing the organism in respiratory secretions, pleural fluid, tissues or exudates. Organisms are rarely found in cerebrospinal fluid (CSF) in cases of meningitis. In the body, *Coccidioides* spp. form spherules, double-walled structures that vary widely in abundance and size. Most spherules are 20-80 μ m in diameter, but some can be as large as 200 μ m. They contain endospores, small, 2-5 μ m globular structures that develop into new spherules when they are released. Spherules containing endospores are diagnostic, while spherules without endospores are presumptive evidence for coccidioidomycosis. Multiple stains can be used.

[Photo: This photomicrograph revealed some of the histopathologic characteristics found within a pus specimen, which was prepared using periodic acid-Schiff (PAS), and which had been harvested from a skin lesion in a case of cutaneous coccidioidomycosis. This particular specimen shows a chlamydospore, or immature spherule of a *Coccidioides immitis* fungal organism. As the reproductive structure, this spherule contains the organism's endospores. Source: CDC Public Health Image Library]

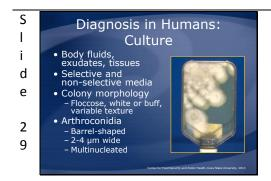

Coccidioidomycosis can also be diagnosed by culturing affected body fluids, exudates or tissue specimens. *C. immitis* and *C. posadasii* can grow on most fungal media; selective and non-selective media should be used. Mold colonies can usually be detected within 4-5 days. When they first appear, the colonies are often gray and membranous and may be difficult to recognize. Older colonies are usually floccose and variable in texture. They become white or buff, but can develop other colors as they age. The hyphae are hyaline and septate. Arthroconidia are not found in young colonies, but develop as the colony ages, and can be used for presumptive identification. They tend to be barrel-shaped and are approximately 2 to 4 μ m in width, thick-walled and usually multinucleated. When combined with serology, or with the detection of endospores inside spherules on direct microscopy, the presence of arthroconidia is diagnostic.

[Photo: Sabouraud's dextrose agar culture of *Coccidioides immitis* with chloramphenicol and cycloheximide after 2 wks. Source: CDC Public Health Image Library]

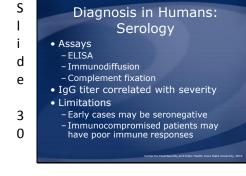

Serological assays include enzyme-linked immunosorbent assays (ELISA) and immunodiffusion, which can detect both IgM and IgG, and complement fixation, which detects IgG. A quantitative complement fixation or quantitative immunodiffusion test can be used to monitor changes in IgG titers. Specific IgM can usually be detected within 1-3 weeks after infection. Specific IgG can be found starting 2-3 weeks after exposure, but in some patients it can take several months to develop. Early cases may be seronegative, and immunocompromised patients may have poor immune responses. IgG titers are usually correlated with the severity of the infection in humans, and high or increasing titers may suggest dissemination. The detection of antibodies in CSF is often the only way to diagnose coccidioidal meningitis, because organisms are rarely found in this condition.



Species Affected

T i Clinical cases common - Dogs, llamas d – Non-human primates е Disease less common - Cats – Horses 3 • Disease rare 4 Cattle, sheep, pigs

Coccidioides spp. infections have been reported in many domesticated, captive exotic or wild mammals, as well as in some reptiles. Clinical cases are relatively common in dogs, llamas, nonhuman primates, and many nonnative species kept in zoos in endemic regions. They are also seen in cats and horses. Overt disease has rarely been documented in cattle, sheep or pigs, although lung lesions may be found at slaughter. Among wild animals, severe or fatal illness has been seen in sea otters, a bottlenose dolphin and cougars, and lesions have been reported in other species including covotes, nine-banded armadillos (Dasypus novemcinctus) and desert rodents. Coccidioides spp. do not seem to affect birds. [Photo: (Top) German Shepherd. Source: Public Domain, www.pixabay.com; (Bottom) Llama. Source: JohannDreo/WikimediaCommons]

S I i d

e

3

5

Incubation in Animals

- Primary pulmonary infection - Usually symptomatic within 1-4 weeks Disseminated disease
- Months to years after initial exposure • Illness similar to human disease - Primarily respiratory disease
- Dissemination to any tissue/organ
- occurs (varies by species)

S Disease in Dogs T i Infection may be subclinical Clinical disease d Primary pulmonary most common е Chronic chough • Weight loss Solitary lung nodules 3 Disseminated disease Bones (appendicular skeleton) 6 • CNS (granulomatous)

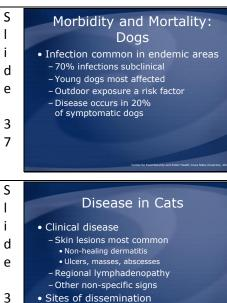

- Sites of dissemination - Similar to doos
- Clinical signs variable

8

Primary pulmonary infections usually become symptomatic one to four weeks after exposure, while disseminated disease can occur months to years later. Coccidioides spp. infections in animals vary from asymptomatic to severe and fatal. As in humans, coccidioidomycosis is primarily a respiratory disease, but in some cases, the organisms disseminate to other tissues. The most common sites of dissemination vary with the species, but nearly any tissue or organ can be affected. Dissemination may or may not be accompanied by signs of systemic illness.

Many dogs may be infected subclinically. Primary pulmonary infection is the most common form in dogs that become ill. Affected animals often have a chronic cough, which may be dry, or moist and productive. Weight loss and anorexia are common. Lung lesions, including solitary nodules similar to those found in humans, can be seen in some asymptomatic dogs. Coccidioides spp. disseminates most often to the bones, especially those of the appendicular skeleton, and causes lameness and pain. Other reported sites of dissemination include the lymph nodes, skin, subcutaneous tissues, CNS, heart, liver, spleen, kidney, eyes, testes and prostate gland. In dogs, CNS invasion in dogs is usually characterized by granulomatous lesions rather than meningitis, and seizures are the most common sign. [Photo: (Top) X-ray of coccidioidomycosis in dog lung and chest cavity. (Bottom) Coccidioidomycosis in bone of dog. Source: The University of Arizona, Valley Fever Center for Excellence at

https://www.vfce.arizona.edu/valleyfeverinpets/vfid-symp.aspx] Coccidioides spp. infections seem to be common among dogs in endemic areas. Approximately 70% of these infections are estimated to be subclinical. Infections are more common in young adult dogs and those that spend more time outdoors. Disease is estimated to occur in 20% of symptomatic dogs, but higher percentages have been reported in some studies. There are no long-term studies to determine whether recrudescence occurs in asymptomatically infected dogs.

In cats, skin lesions seem to be the most common presenting sign. They may appear as non-healing dermatitis, ulcers, masses, abscesses or chronic draining tracts. Regional lymphadenopathy is possible, and nonspecific signs such as fever, lethargy, weight loss and anorexia are common. Severe weight loss can be the only sign in some cats. Many cats have lung lesions without these signs. Other sites of dissemination are similar to the dog, although the bones do not seem to be involved as often. As in dogs, dissemination to the CNS usually causes granulomas; however, the clinical signs are more variable in cats, and may include incoordination, seizures, hyperesthesia, and changes in behavior. Ocular disease can also be seen.

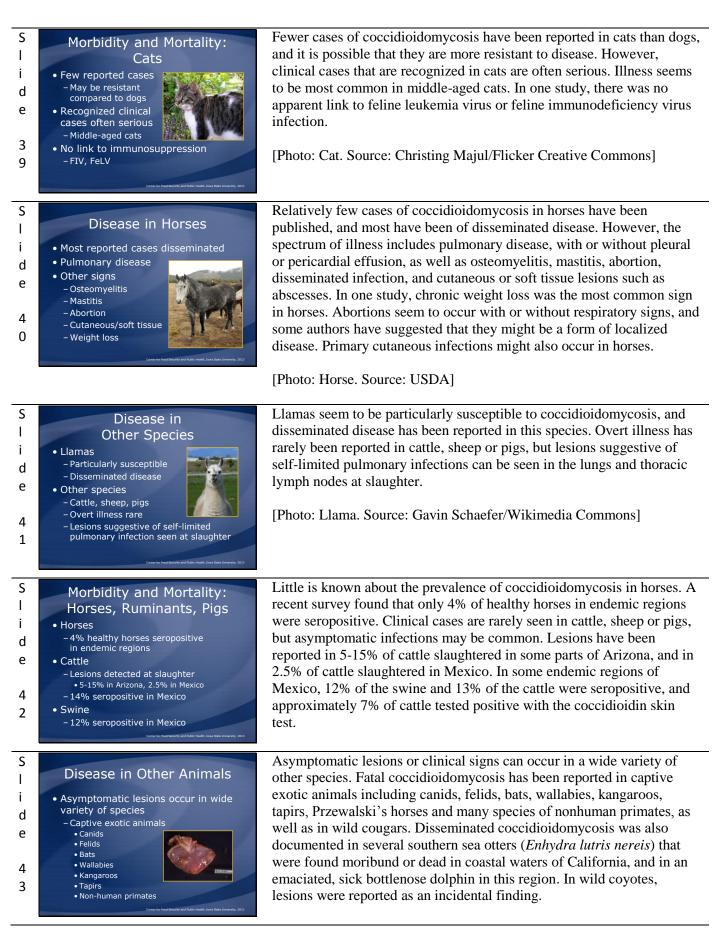

[Photo: Wallaby, kidney. The kidney is distorted by multiple variablysized firm pale raised nodules (granulomas). Source: Dr. C. Andreasen, Iowa State University, College of Veterinary Medicine, Department of Veterinary Pathology]

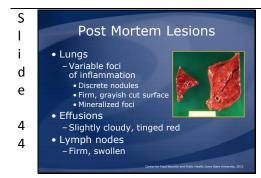

Gross lesions may be either disseminated or limited to the lungs, mediastinum and thoracic lymph nodes. The lungs are often involved, even in disseminated disease where the primary complaint is not respiratory. The lesions are characterized by foci of inflammation, which may be red to yellow, gray or white; miliary or nodular; and firm, caseous or liquefactive. Discrete nodules of variable size with a firm, grayish cut surface are often found. Mineralized foci may also be present. Effusions caused by *Coccidioides* spp. are slightly cloudy, and are frequently tinged with red. If the heart is involved, the pericardium may be thickened and fibrotic, and it can be adhered to the epicardium. Affected lymph nodes are firm and swollen. Varying placental lesions have been reported in horses that aborted.

[Photo: Dog, lung. Cross section of lung reveals multifocal to coalescing pale firm areas (granulomas). Source: Armed Forces Institute of Pathology/CFSPH]

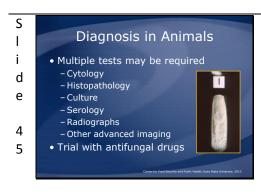

Establishing a diagnosis of coccidioidomycosis may be challenging in animals, and multiple tests including cytology, histopathology, culture and serology may be necessary. Adjunct tests such as radiographs can be helpful. Pulmonary lesions and hilar lymphadenopathy may be identified in small animals with respiratory disease, while animals with bone disease have lytic and proliferative lesions, with periosteal new bone formation. Advanced imaging studies may be useful in some cases. A trial with antifungal drugs is sometimes used to establish a presumptive diagnosis when other methods fail or are unacceptably invasive (e.g., a granuloma in the brain).

[Photo: This photograph depicted a slant culture growing *Coccidioides immitis* fungal organisms on a medium of glucose PhytoneTM, yeast extract, while contained within a 25 X 150mm test tube. Source: Lucille Georg/CDC Public Health Image Library]

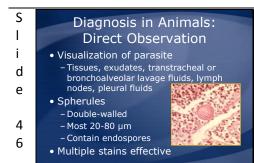

Coccidioidomycosis can be diagnosed by visualizing the parasites in tissues, exudates, transtracheal or bronchoalveolar lavage fluids, lymph nodes and pleural fluid. In the body, *Coccidioides* spp. form spherules, double-walled structures that vary widely in abundance and size. Most spherules are 20-80 μ m in diameter, but some can be as large as 200 μ m. They contain endospores, small, 2-5 μ m globular structures that develop into new spherules when they are released. Spherules containing endospores are diagnostic, while spherules without endospores are presumptive evidence for coccidioidomycosis. In rare cases, the organisms may form hyphae in tissues or air spaces in the lung. As in humans, multiple stains can be used.

[Photo: Histopathology of coccidioidomycosis of lung - mature spherule with endospores of *Coccidioides immitis*. Source: CDC Public Health Image Library]

Coccidioidomycosis can also be diagnosed by culturing affected body fluids, exudates or tissue specimens. In-house fungal culture is not advisable, because the arthroconidia from mature cultures are readily aerosolized and inhaled. Several types of media can be used. As in humans, colonies can usually be detected within 4-5 days. Young colonies are often gray and membranous, becoming white or buff, floccose, and variable in texture as they age. The hyphae are hyaline and septate. Arthroconidia, which develop with age, tend to be barrel-shaped and are 2 to 4 μ m in width, thick-walled and usually multinucleated. When combined with the presence of spherules containing endospores on direct microscopy, the presence of arthroconidia is diagnostic. Genetic probes to confirm the organism's identity are used routinely in human laboratories, but veterinary laboratories will usually only report the presence of arthroconidia.

Serology can be useful, but the techniques and their interpretation are not as well established in animals as humans. Agar gel immunodiffusion (AGID) assays for IgG and IgM are the most frequently used serological tests. ELISAs to detect IgM and IgG and the latex particle agglutination (LA) test for IgM are more sensitive than AGID, but can have falsepositive results. In dogs and cats, positive results in these tests should be confirmed with AGID. In infected dogs, IgM can usually be detected within 2 to 5 weeks, and IgG develops approximately 8 to 12 weeks after infection. Unlike humans, the magnitude of the IgG titer does not seem to correlate with the severity of the disease in dogs, and titers in symptomatic and subclinically infected animals overlap. Serology may be a weak diagnostic tool in cats. In horses, limited studies suggest that even low titers may indicate active infections in horses if there are clinical signs.

I	Culture
i	 Body fluids, exudates, tissues
d	 In-house culture not advised Selective and non-selective media
e	Colony morphology Older colonies
4	Floccose, white or buff, variable texture Arthroconidia
7	 Barrel-shaped, 2-4 µm wide, multinucleated
	Center for Food Security and Public Health, Iowa State University, 2013

Diagnosis in Animals:

Serology

 Techniques and interpretation not well established in animals

• IgM: 2-5 weeks; IgG: 8-12 weeks

IgG titer not linked to severity

Diagnosis in Animals:

S

S

I

i

d

e

4

8

Assays

– ELISA

- AGID (most used)

- Latex particle agglutination

S I i d e

4

9

Antifungal drugs

 Common practice Regimen can be problematic

Treatment in Animals

- Adverse effects
- Long term treatment required – Useful drugs
 - Amphotericin B, Ketoconazole, Itraconazole, Fluconazole

Dogs and cats with clinical coccidioidomycosis are usually treated with antifungal drugs. It is not known how many animals with primary respiratory disease would recover on their own, but significant numbers of dogs developed disseminated disease before oral antifungals became available. For this reason, treatment became common practice. There is some debate about this practice, since these drugs can have adverse effects and must often be given for months.

Antifungal drugs that have been used in dogs and cats include amphotericin B and azole drugs such as ketoconazole, itraconazole and fluconazole. There are a few reports of successful treatment of horses with conditions such as pulmonary coccidioidomycosis or vertebral osteomyelitis. Most animals are treated for at least 6-12 months. In disseminated disease, treatment is often continued for one to several years. Relapses can be seen.



biosafety level 3 for all fungal laboratories

